Célula Epitelial Colunar Ciliada

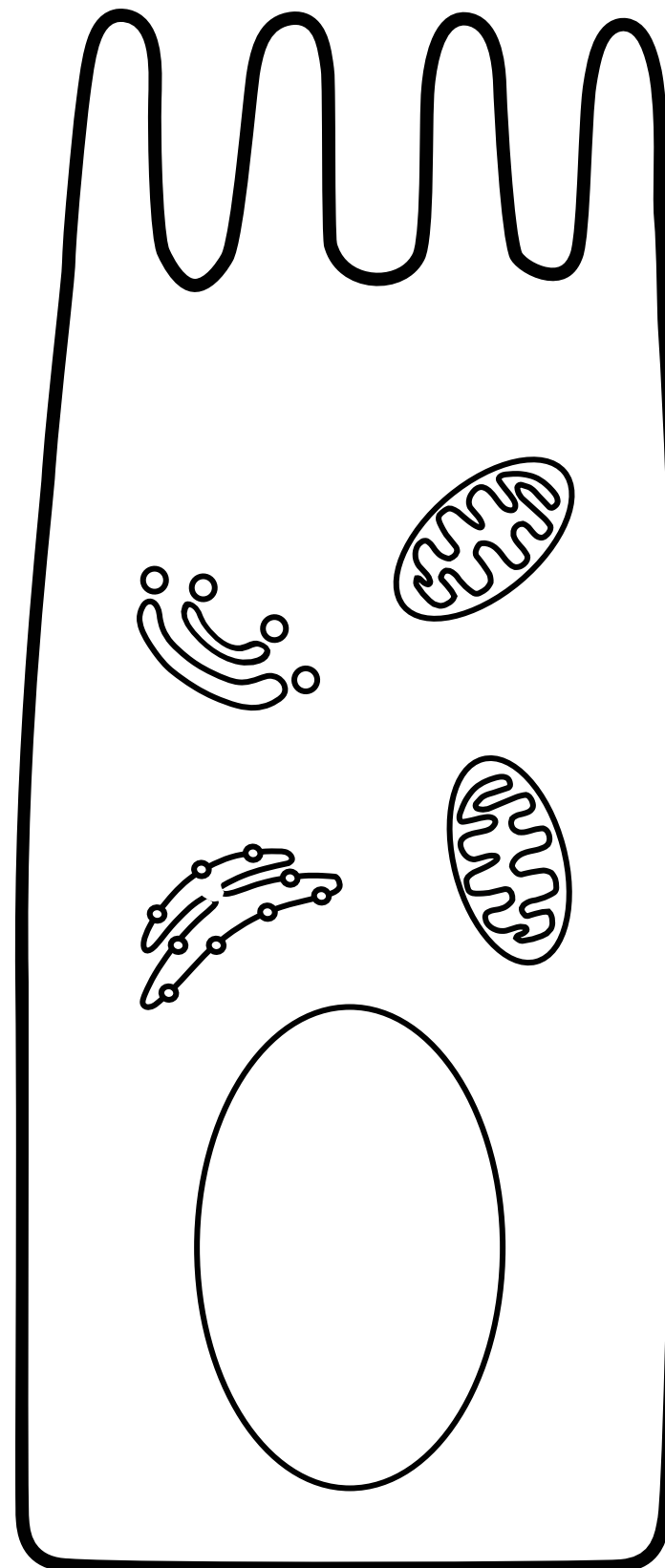

Legenda

Membrana Plasmática



Núcleo



Mitocôndria



Retículo Rugoso



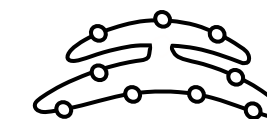

Complexo de Golgi

