Célula Epitelial Colunar com Microvilos

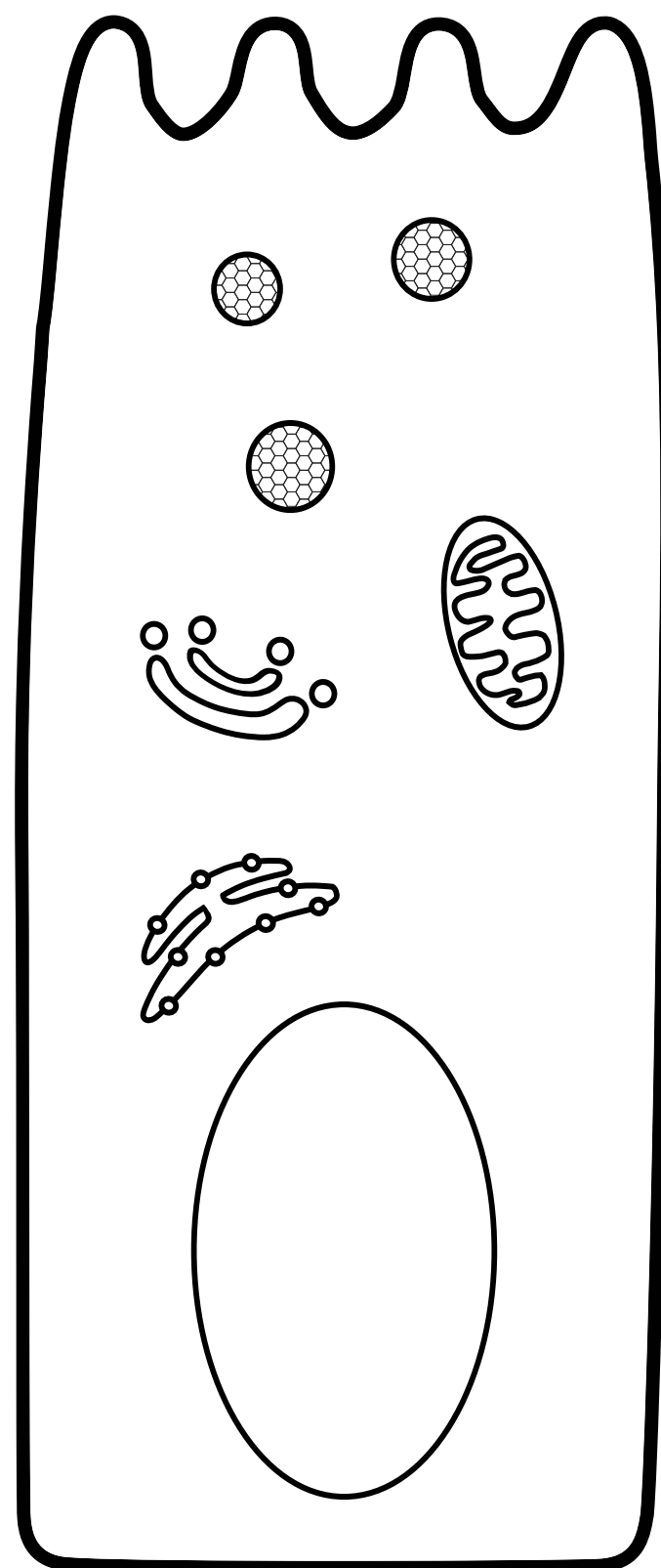

Legenda

Membrana Plasmática



Núcleo



Mitocôndria



Retículo Rugoso



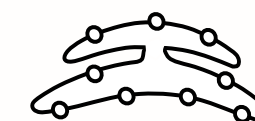

Complexo de Golgi



Vesícula de Secreção

