Célula Muscular Estriada Esquelética

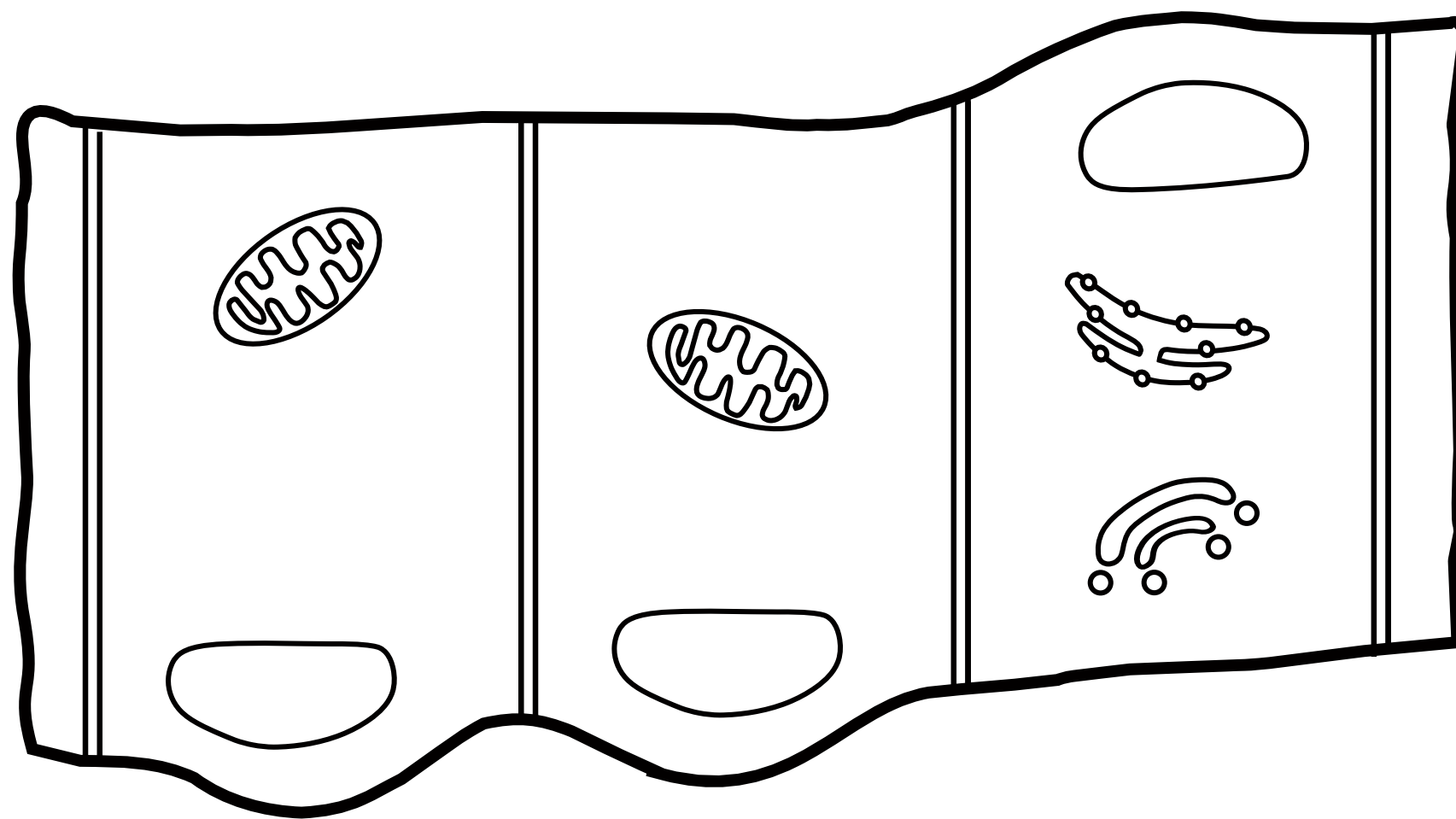

Legenda

Membrana Plasmática



Núcleo



Mitocôndria



Retículo Rugoso



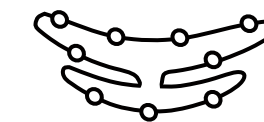

Complexo de Golgi



Estrias Transversais

